Axis Scientific Premium Life-Size Muscled Arm In 7 Parts

A-104284







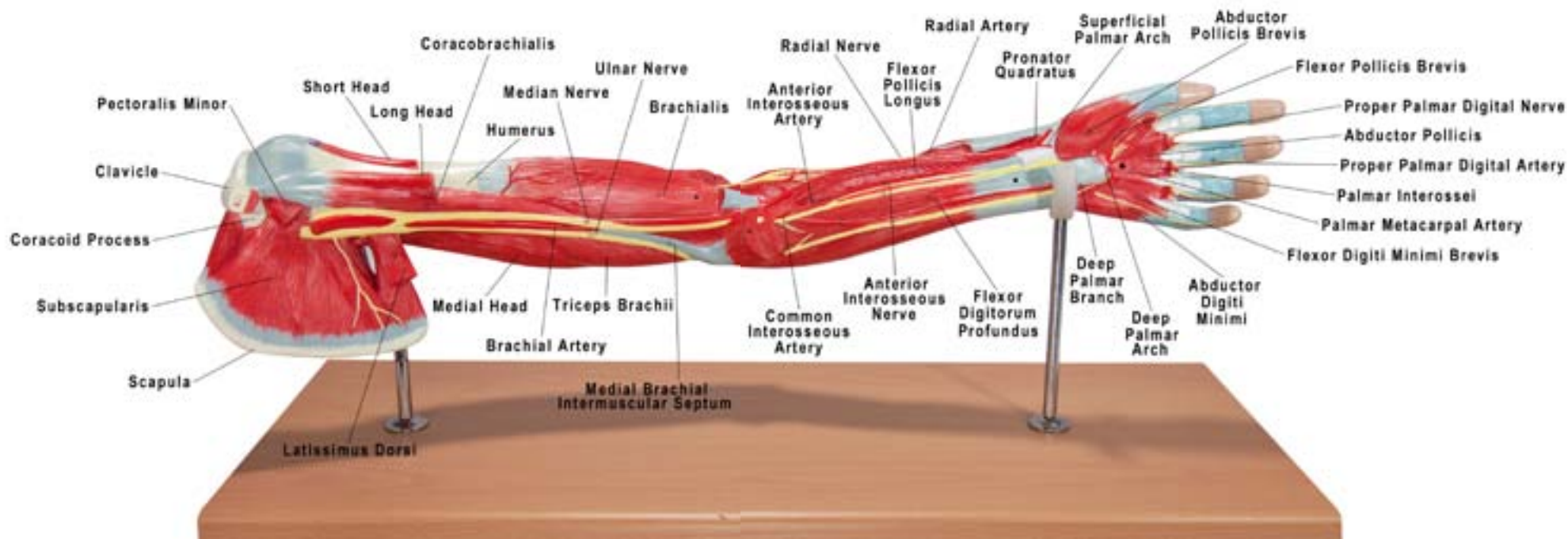

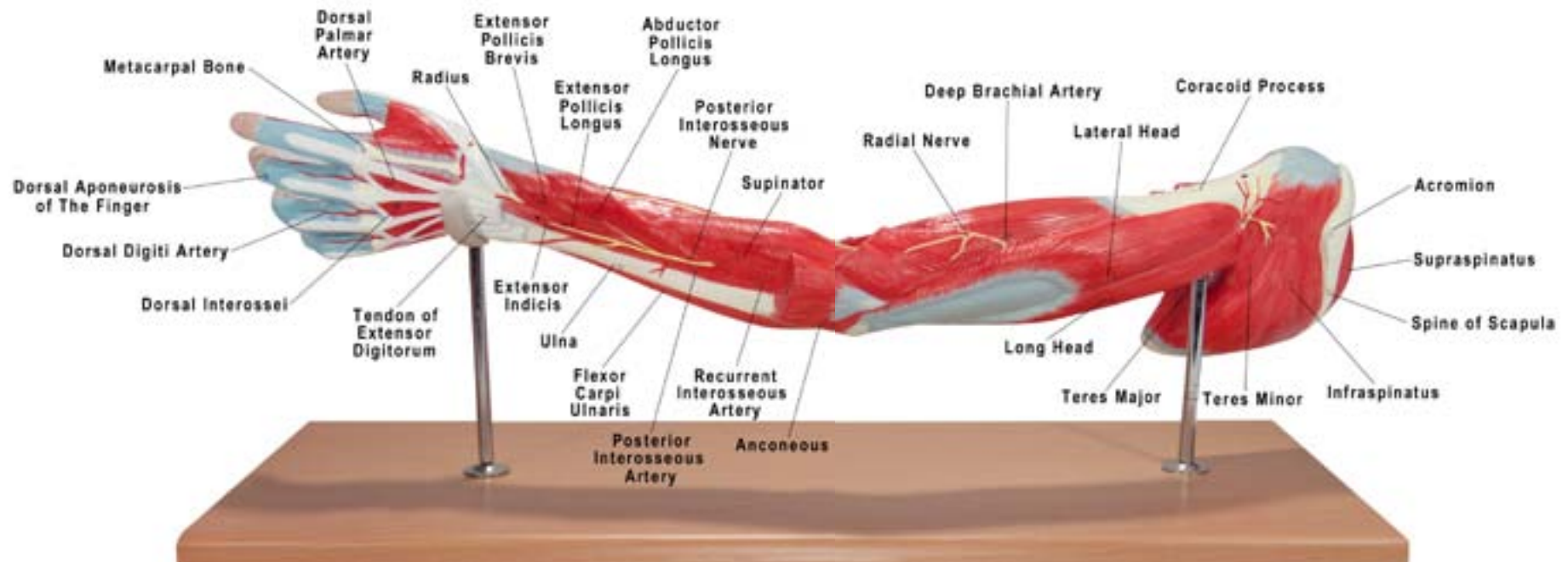

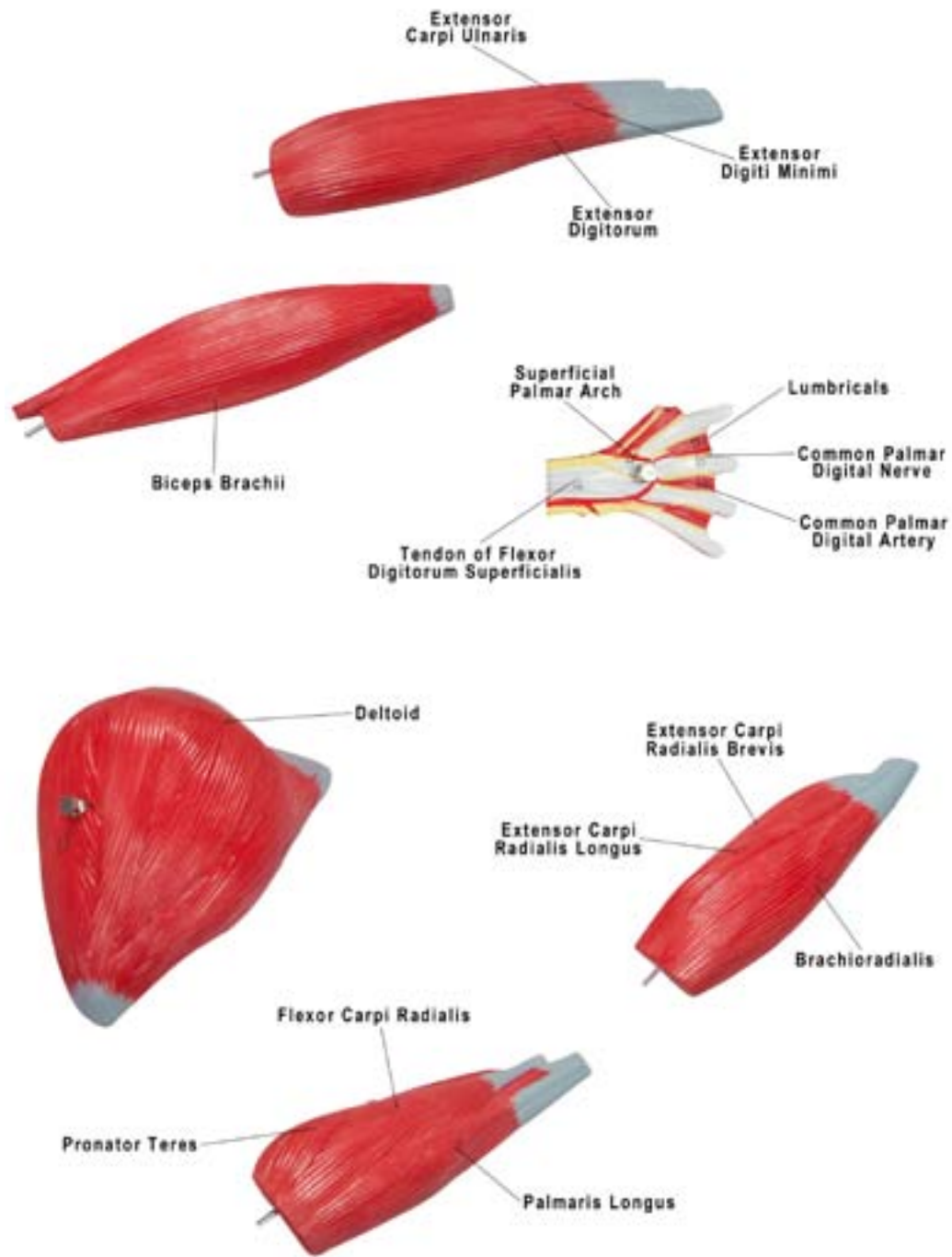

1. Clavicle
2. Scapula
3. Spine of Scapula
4. Acromion
5. Coracoid Process
6. Subscapularis
7. Subclavius
8. Latissimus Dorsi
9. Pectoralis Minor
10. Supraspinatus
11. Infraspinatus
12. Teres Minor
13. Teres Major
14. Deltoid
15. Humerus
16. Biceps Brachii
- 16a. Long Head
- 16b. Short Head
17. Coracobrachialis
18. Brachialis
19. Brachial Artery
20. Median Nerve
21. Ulnar Nerve
22. Triceps Brachii
 - a. Medial Head
 - b. Long Head
 - c. Lateral Head
23. Olecranon
24. Radial Nerve
25. Deep Brachial Artery
26. Medial Brachial Intermuscular Septum
27. Brachioradialis
28. Pronator Teres
29. Flexor Carpi Radialis
30. Palmaris Longus
31. Flexor Carpi Ulnaris
32. Flexor Digitorum Superficialis
33. Flexor Pollicis Longus
34. Flexor Digitorum Profundus
35. Pronator Quadratus
36. Radial Artery
37. Ulnar Artery
38. Common Interosseous Artery
39. Anterior Interosseous Artery
40. Anterior Interosseous Nerve
41. Superficial Palmar Branch
42. Extensor Carpi Radialis Longus
43. Extensor Carpi Radialis Brevis
44. Extensor Digitorum
45. Extensor Digiti Minimi
46. Extensor Carpi Ulnaris
47. Anconeus
48. Supinator
49. Abductor Pollicis Longus
50. Extensor Pollicis Brevis
51. Extensor Pollicis Longus
52. Extensor Indicis
53. Ulna
54. Radius
55. Recurrent Interosseous Artery
56. Posterior Interosseous Artery
57. Posterior Interosseous Nerve
58. Abductor Pollicis Brevis
59. Flexor Pollicis Brevis
60. Tendon of Flexor Digitorum Superficialis
61. Lumbricals
62. Flexor Digiti Minimi Brevis
63. Abductor Digiti Minimi

-
64. Superficial Palmar Arch
 65. Deep Palmar Branch
 66. Deep Palmar Arch
 67. Common Palmar Digital Artery
 68. Proper Palmar Digital Artery
 69. Common Palmar Digital Nerve
 70. Proper Palmar Digital Nerve
 71. Adductor Pollicis
 72. Palmar Interossei
 73. Palmar Metacarpal Artery
 74. Metacarpal Bone
 75. Tendon of Extensor Digitorum
 76. Dorsal Aponeurosis of The Finger
 77. Dorsal Interossei
 78. Dorsal Palmar Artery
 79. Dorsal Digital Artery

